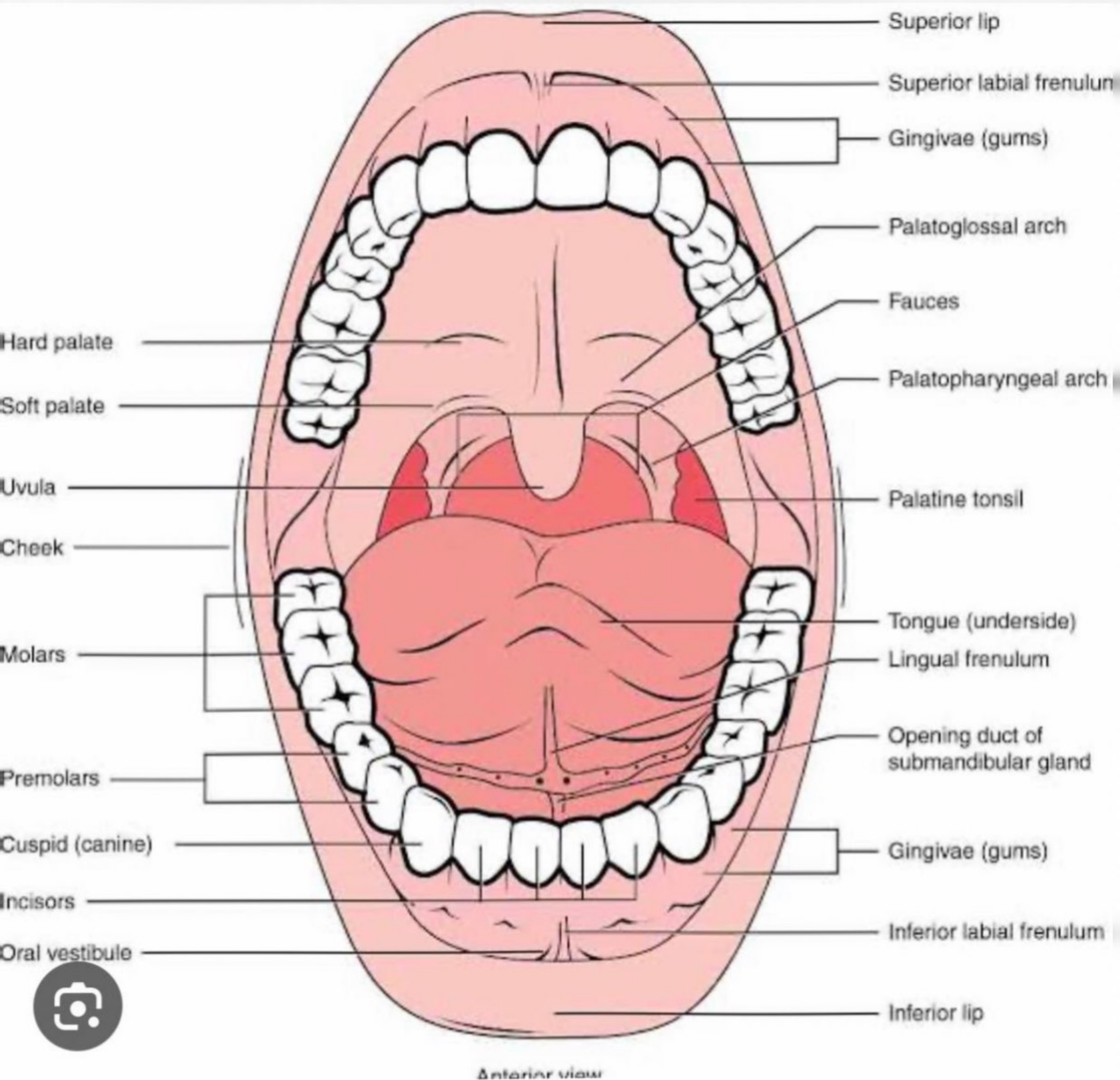




crown

root

enamel

dentin

pulp

gum
(gingiva)

cementum

blood
vessels

periodontal
ligament

lateral
canals

nerve

Tooth Anatomy

• Macro-anatomy of the tooth - Crown, Root, Neck

Micro-anatomy



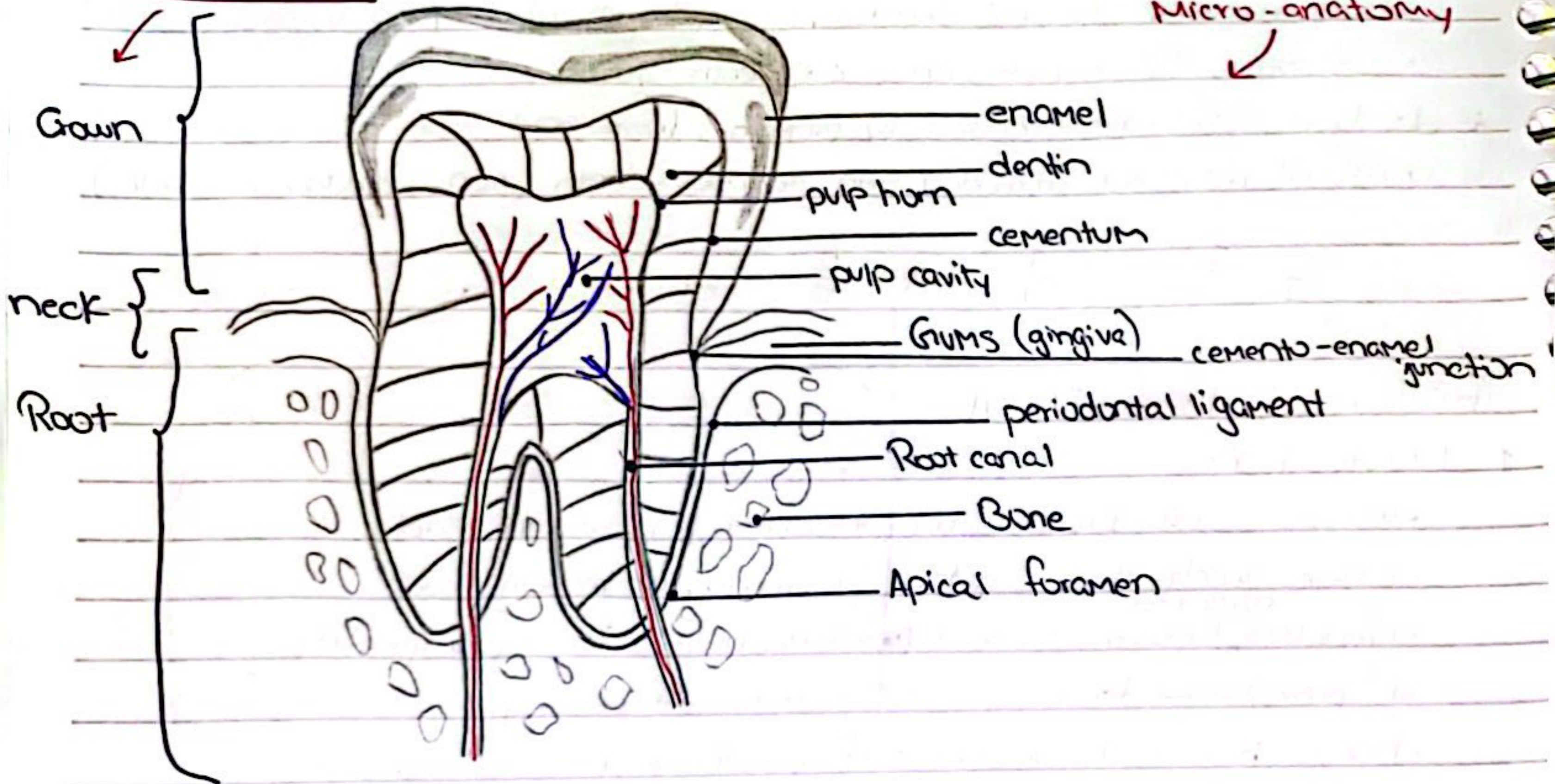

«Micro. Anatomy of the tooth»

